

Dermatology
Notes

Pyoderma Gangrenosum



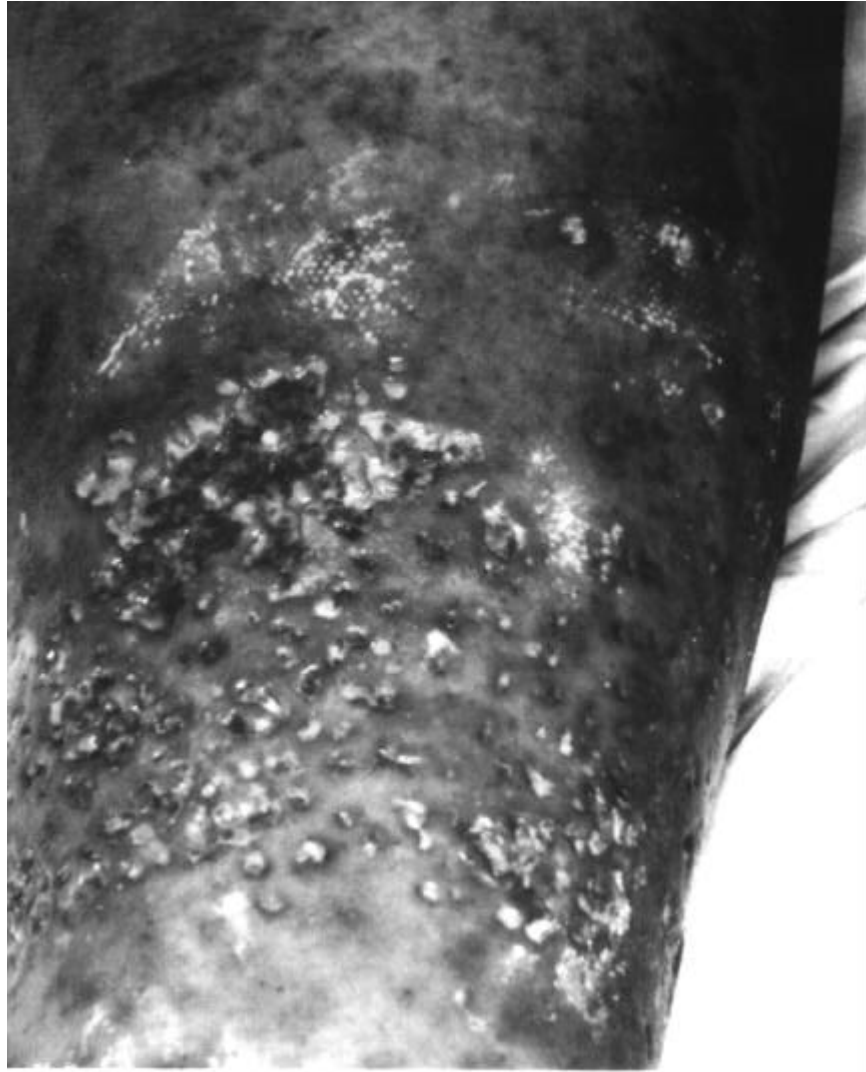

LEG ULCERS with crater-like holes are characteristic manifestation of pyoderma gangrenosum. This condition is prominently associated with Crohn's Disease and with ulcerative colitis, but can result from a number of other disorders. —*Michael Fellner, M.D., and Mark Lebwohl, M.D.*

OCTOBER/NOVEMBER 1998 NUMBER 5 & 6 VOLUME 65:426