

AIDS-Related Kaposi's Sarcoma



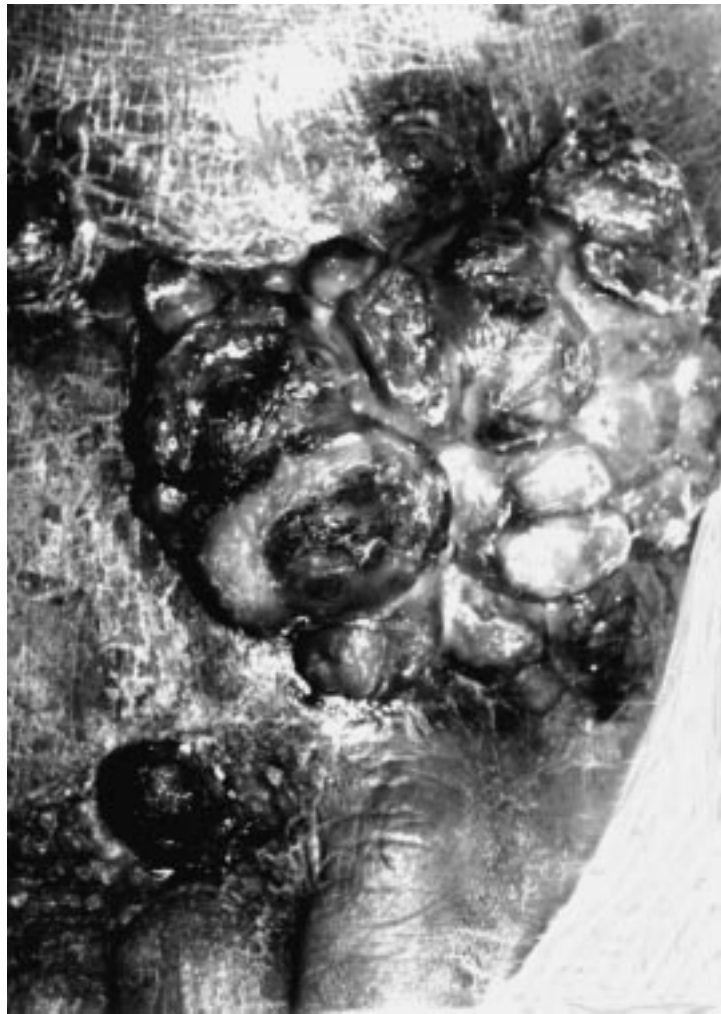

ULCERATING, vegetating lesions of Kaposi's sarcoma are rarely seen now that effective retroviral therapy exists.

—Donald Rudikoff, M.D., and Mark G. Lebwohl, M.D.